Twisted pull-through in Hirschsprung's Disease: A rare surgical complication

Domingas Atouguia¹, Manuel Ramalhete¹, Tiago Tuna¹, Miguel Campos¹

1 – Pediatric surgery department, Unidade Local de Saúde de São João, Porto;

Aim of the study



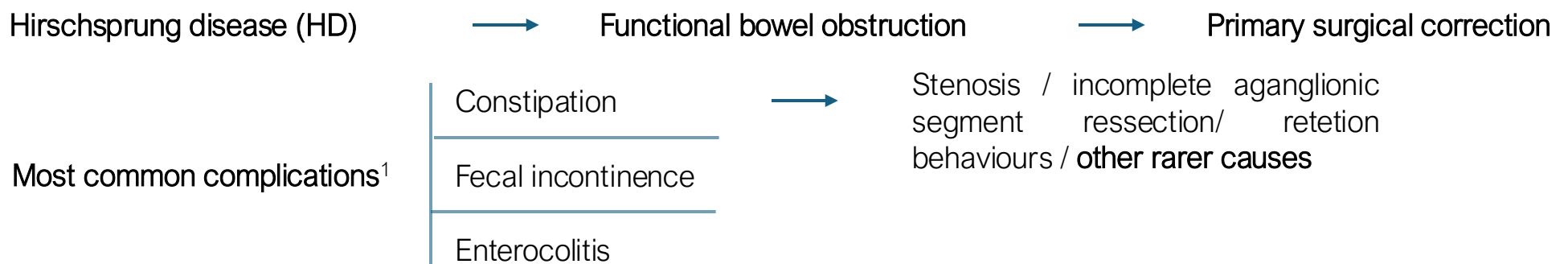

Case description



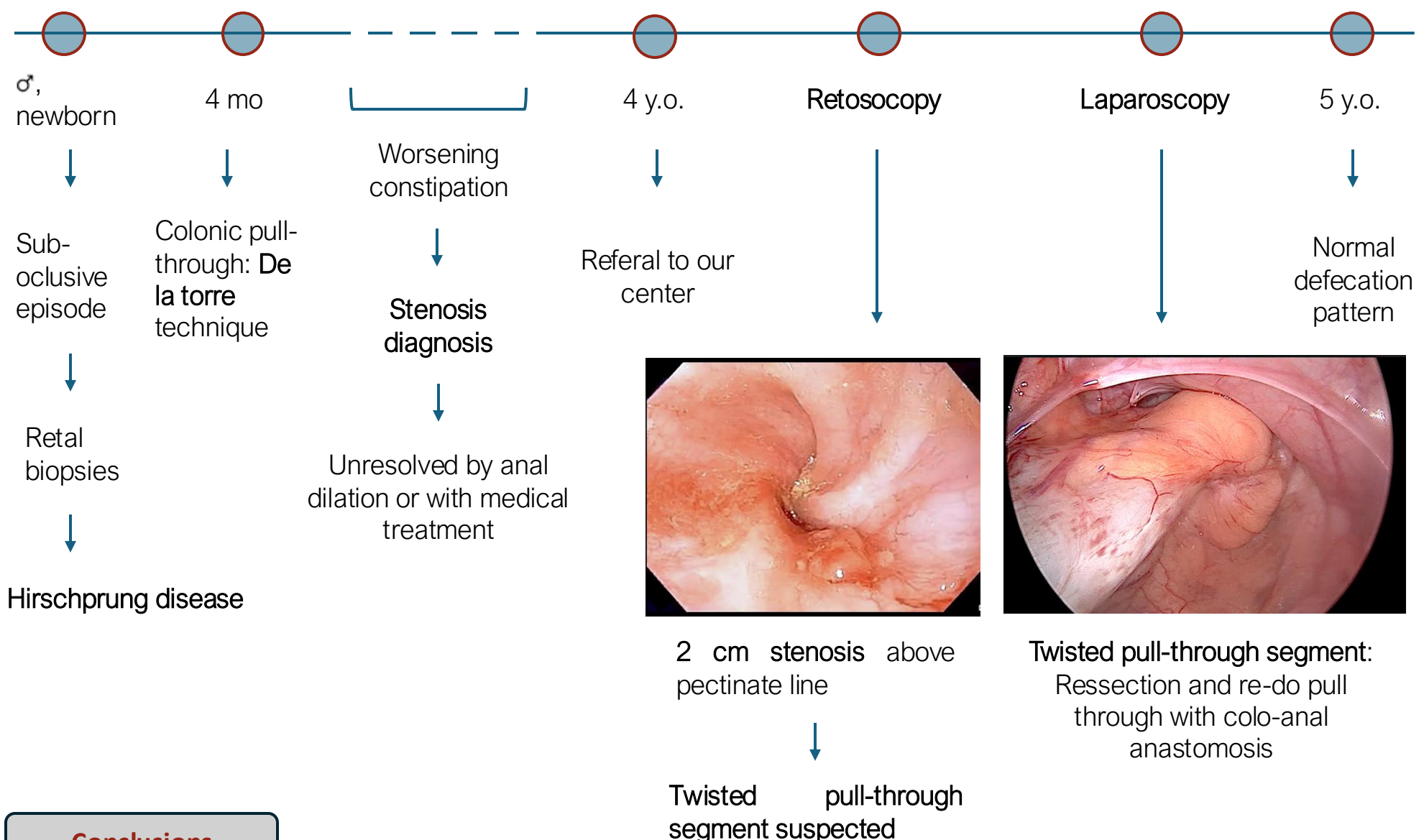

Conclusions

- Twisted segment of a colonic pull-through is a **rare surgical complication**²
- Retoscopy is a useful **diagnostic tool** in a presumed **stenosis**
- Timely diagnosis and surgical intervention are **essential** for future outcomes